



ISSN:2456-9836
ICV: 60.37

Case Study

A Metaplastic Carcinoma of Ectopic Breast In Axilla Mimicking A Cutaneous Epidermoid Carcinoma: A Differential Diagnosis Not To Disregard

S. Berrada¹, M. Quaboul², L. Elhamri¹, Y. Benchamkha², M. Khouchani³, H. Rais¹

¹Department of Pathology, FMPM-UCA, CHU Mohammed VI, Marrakech, Morocco

²Department of Plastic and Reconstructive Surgery, FMPM-UCA, CHU Mohammed VI, Marrakech, Morocco

³Department of Radiotherapy, FMPM-UCA, CHU Mohammed VI, Marrakech, Morocco

ARTICLE INFO

ABSTRACT

Article History:

Received on 10th Jan, 2019
Peer Reviewed on 24th Jan, 2019
Revised on 17th Feb, 2019
Published on 24th Feb, 2019

Keywords:

Breast ; Metaplastic Carcinoma;
Ectopic Breast Tissue, Squamous
Cell Carcinoma Of Skin

Metaplastic carcinomas (MC) of the breast constitute a heterogeneous group of tumors, characterized by the presence of squamous or sarcomatoid differentiation. It is a rare type of malignant epithelial neoplasm that arises from the breast, and whose diagnosis is based on histology and immunochemistry. Location in ectopic breast tissue (EBT) in axilla is extremely rare, and when it ulcerates, it can mimic squamous cell carcinoma of skin. We report an unusual clinical case of a 61-year-old woman with metaplastic carcinoma in axillary ectopic breast, falsely diagnosed as a squamous cell carcinoma of skin.

Br J Phar Med Res Copyright©2019, **Sofia Berrada** et al. This is an Open Access article distributed under the terms of the Creative Commons Attribution 4.0 International License (<http://creativecommons.org/licenses/by/4.0/>), allowing third parties to copy and redistribute the material in any medium or format and to remix, transform, and build upon the material for any purpose, even commercially, provided the original work is properly cited and states its license.

Corresponding Author: *Sofia Berrada, Department of Pathology, FMPM-UCA, CHU Mohammed VI, 40000, Marrakech, Morocco.*

INTRODUCTION:

Metaplastic carcinoma (MC) encompasses a group of neoplasms characterized by differentiation of the neoplastic epithelium into squamous cells and / or mesenchymal-looking elements [1,2] including but not restricted to spindle, chondroid, osseous, and rhabdomyoid cells according to the fourth edition of the world Health Organization (WHO) classification of tumours of the breast, published in 2012 [3]. It is a very rare neoplasm accounting for 0.2–5% of all invasive breast cancers [4,5,6,7]. The ectopic breast tissue (EBT) result of alterations in mammary development and growth et may occur along primitive milk line, from axilla to groin. The most common location is axilla comprising 55-65%. EBT can be the site of pathologic process or physiologic change affecting the normal breast tissue. To date, a few cases of metaplastic carcinoma have been published, especially in this rare location. The aim of this study is to discuss the clinical, histological, immunohistochemical, therapeutic features as well as the differential diagnosis of a metaplastic carcinoma in an axillary EBT and compare them with literature data.

Case presentation

We report the case of 61-year-old patient with no family history of cancer. She was consulted for a right axillary lump evolving for 4 months, gradually increasing in volume. The initial physical examination revealed the presence of a right ulcerated and burgeoning axillary mass measuring 6 cm in diameter, well limited and painful on palpation. It was adherent to the skin but movable in relation to the deep plane. There were no inflammatory sign in the right breast or retraction of the nipple and/or areola. The left breast showed no abnormalities. There were no right or left axillary

lymph nodes. A thoracoabdominal pelvic computed tomographic scan was performed and revealed the presence of a voluminous mass with extensive necrosis in right axillary breast associating to a infracentimetric axillary lymphadenopathy. The patient had a wide excision with axillary node dissection. The pathological examination revealed poorly differentiated and infiltrating squamous cell carcinoma of skin. The resection margins were healthy and there were no positive lymph nodes. But the radiotherapist was convinced the tumor was of mammary origin, the reason why he requested a reexamination of the slides. Histologic observations revealed infiltrative malignant tumour composed of nests and glandular structures of epithelial cells. The tumour cells were large-sized, clear cytonuclear atypia with mitotic activity. Some cells had abundant eosinophilic cytoplasm and a large, often vesicular, nucleus evoking the presence of squamous differentiation. This proliferation was admixed with chondroid matrix containing lacunar spaces and rare chondrocytes. The stroma was myxoid and desmoplastic. There was a perineural and vascular invasion. The resection limits were healthy. Eight lymph nodes were explored, and involvement was found zero node negative/8 node explored. The immunohistochemical analysis (IHC) identified expression of cytokeratin (AE1/AE3).

The tumour cells also displayed nuclear expression of P63 and cytoplasmic expression of anti Epidermal Growth Factor Receptor EGFR. There were intense nuclear expression (40%) of KI67. The tumor was unreactive to estrogen receptor (ER) and progesterone receptor (PR) and did not express human epidermal growth factor receptor 2 (HER2). The final diagnosis was metaplastic carcinoma with chondroid differentiation in EBT in axilla.

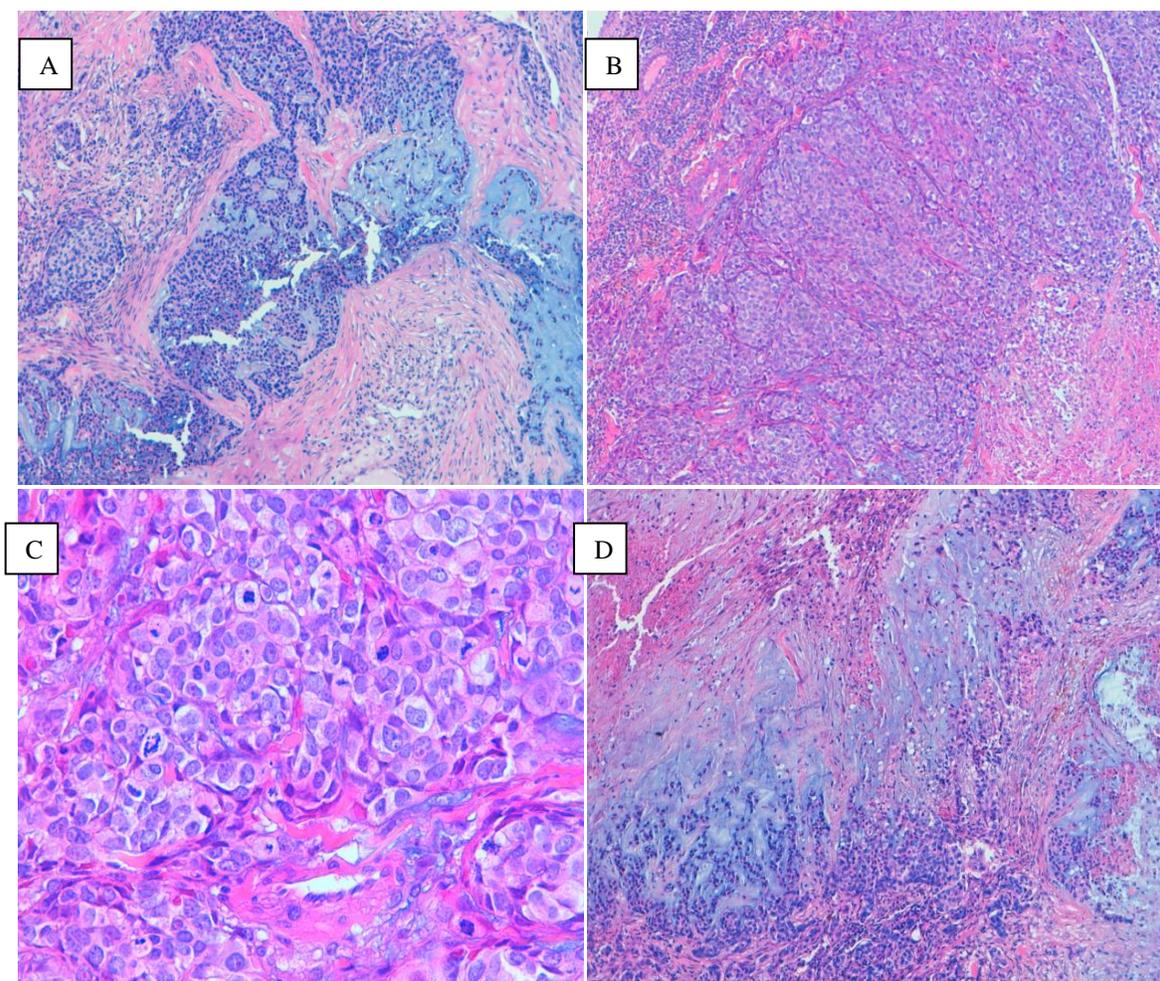

Figure 1. A+B : Metaplastic carcinoma of breast composed of nests and glandular structures of epithelial cells. The tumour cells were large-sized, clear cytonuclear atypia with mitotic activity. Some cells had abundant eosinophilic cytoplasm and a large, often vesicular, nucleus evoking the presence of squamous differentiation. C+D : This proliferation was admixed with chondroid matrix containing lacunar spaces and rare chondrocytes

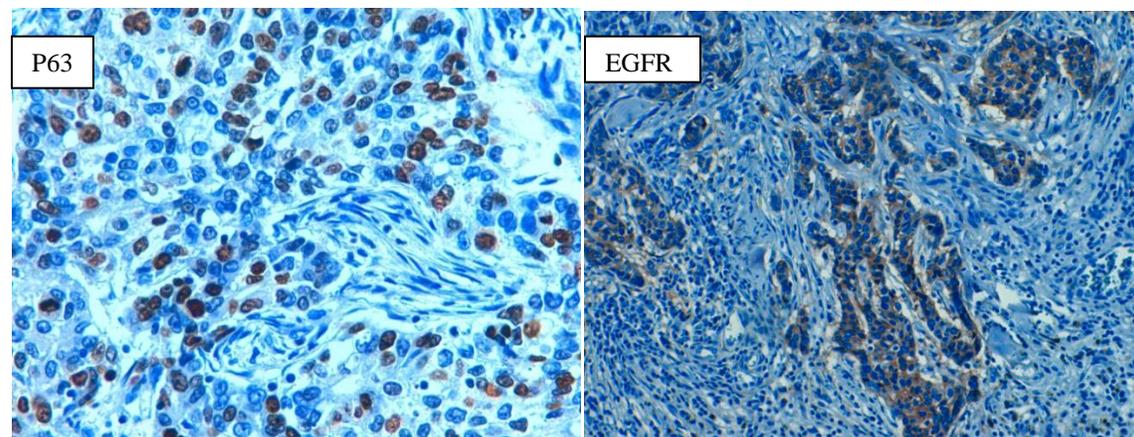

Figure 2. The tumour cells displayed nuclear expression of P63 and cytoplasmic expression of anti Epidermal Growth Factor Receptor EGFR.

DISCUSSION:

The primary milk line develops in the human embryo at 6-week gestation. This line forms a ridge of ectoderm joining the bases of the upper and lower limb buds on either side of the ventral trunk from the mid-axilla through the normal breasts and then inferiorly to

the medial groins [8]. Ectopic breast tissue (EBT) arises when the primitive mammary tissue fails to regress after the development of mammary ridge except in the pectoral region [9]. It can occur anywhere along the milk lines (Fig 3) mostly in axilla [10].

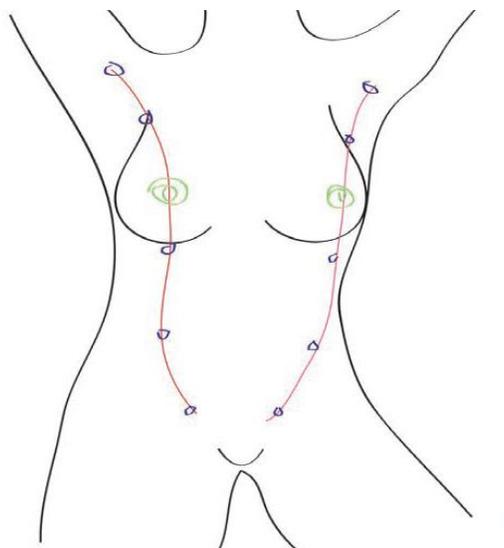

Fig 3 : The "milk line." Usual locations of ectopic breast along the milk line

Histologically, it consists of an organized ductal system communicating with its overlying skin. Benign and malignant disease processes that can occur in the orthotopic breast can also arise in ectopic breast tissue. Carcinoma in the axillary EBC is extremely rare, accounting 0,3% of all breast malignancies [11]. The most common histological subtype in this location is ductal carcinomas [12]. Other histological subtypes can be seen especially medullary and lobular carcinomas [12,13]. The breast cancer presentation of our case is very uncommon, and only a few cases have been reported in the literature. The conclusion of the pathology report was metaplastic carcinoma with chondroid differentiation in the axillary ectopic breast tissue.

Metaplastic carcinoma constitute a specific subtype of breast cancers according to the fourth edition of the WHO classification of tumours of the breast, published in 2012 [3]. It comprises a heterogeneous group of neoplasms that may be either entirely composed of metaplastic elements, or a complex admixture of carcinoma and metaplastic areas [3].

Their origin has been subject of controversy. The most probable hypothesis is the possible metaplasia of a cell that is epithelial, myoepithelial or totipotent reserve cells in another type of epithelial or mesenchymal cells [10].

Metaplastic carcinoma is diagnosed in postmenopausal women, and the average age at presentation is 55 years. It presents similar clinical features and imaging aspects to other estrogen-receptor (ER)-negative invasive carcinomas of no special type (NST) [14-15], hence the importance of histological analysis, which makes possible histochemical analyses. Macroscopically, metaplastic carcinomas tend to be relatively large tumours, compared to invasive carcinomas NST, with a mean size of 3.9cm (range, 1.2 to > 10 cm) [16]. They can either be well-circumscribed or show an indistinct or irregular border. Cystic degenerative changes are not infrequent [17].

Histologically, metaplastic carcinoma represent various morphological features and all them can be seen in EBT. However, several classifications have

been proposed, namely that of the who 2012 which distinguishes : low-grade adenosquamous carcinomas, fibromatosis-like metaplastic carcinomas, squamous cell carcinomas with acantholytic variant, spindle cell carcinomas, metaplastic carcinomas with mesenchymal differentiation and mixed metaplastic carcinomas. Our case corresponds to the entity metaplastic carcinomas with mesenchymal differentiation characterized by the presence of carcinomatous areas, which can be in the form of glandular tubules, solid clusters and / or foci of squamous differentiation, associated with an admixture of mesenchymal components, including chondroid, osseous, rhabdomyoid and even neuroglial differentiation [14,18,19]. Those mesenchymal components can either appear differentiated with minimal atypia to exhibiting frankly malignant features that to some extent recapitulate the patterns found in true sarcomas of the soft tissues. In such tumours, true chondroid differentiation or chondroid matrix is often found, which aligns with our case.

A more accurate diagnosis is reached mainly using immunohistochemistry. Usual markers are high-molecular-weight keratins, especially keratins 5/6 and 14, and AE1/AE3; have high sensitivity and specificity to identified the epithelial differentiation. Low-molecular-weight keratins are commonly negative [20]. P63, which is expressed in > 90% of metaplastic breast carcinomas, has proven to be a useful marker for the identification of these tumours and for their differentiation with other spindle and mesenchymal malignancies [14,21]. In our case the tumour cells were immunoreactive for P63 and cytokeratin. The overexpression of EGFR was found in 76% of cases, in which only 37% were amplified in insitu hybridation. In our patient, the EGFR was over expressed but not amplified. The majority of these tumours are “triple-negative” and basal phenotype, which are characterised by the absence of expression of ER, PR and HER2 [22,23]. However, a study of 286 cases of metaplastic carcinoma of breast proved that were positive [24]. In another recent study, 5,2% were immunoreactive to ER 5,2% to PR and 10,5% HER2 positive status [25]. The main differential diagnosis depend essentially on the type of metaplasia, but generally the presence of an adenocarcinomatous

component allows the diagnosis of metaplastic carcinoma. The location in EBT of axilla can be misleading, especially in case of squamous metaplasia and can mimic squamous cell carcinoma of skin or metastasis from other sites [26]. In our clinical presentation, the first biopsy favored a squamous cell carcinoma of skin. But a reexamination of the slides, associated with an immunohistochemical complement allowed rectifying the diagnosis. However, other differential diagnosis must be ruled out especially phyllodes tumours, primary sarcoma of breast, desmoid fibromatosis, nodular fasciitis and myofibroblastoma.

Metaplastic carcinoma of breast remains aggressive. However, lymph-node metastases are significantly less frequently found in this group of neoplasm than in invasive carcinomas NST of similar size and grade [14, 27]. In a way akin to other triple-negative breast cancers, distant metastases can be found in the absence of lymph-node metastases, and preferentially affect the brain and lungs. During the diagnosis, our patient had no lymph node involvement or distant metastases. The deficient prognosis of ectopic axillary breast cancer originates from the delay diagnosis and the earlier lymph node extension due to the adjacency of the tumor and lymph nodes. To date, there is no standard strategies therapy for MBC. Generally, the treatment is similar to the invasive carcinomas NST and consists on breast surgery, with axillary node dissection followed by radiotherapy that should be used to minimize local recurrence. The role of chemotherapy in MCB was unclear and it can be used in some metastatic cases. Hormonal therapy and targeted therapy were ineffective because these tumours are generally with a “triple-negative” and basal phenotype (negative for ER, progesterone receptor (PR) and HER2). If the EGFR were positive, treatment by tyrosine kinase inhibitors could be effective [25]. Further clinical trials are necessary to study these new therapies afin de establishing a therapeutic consensus for this group of tumours.

CONCLUSION

We describe a case of a patient with metaplastic carcinoma in EBT in axilla which is extremely rare. This location can simulate squamous cell

carcinoma of skin, but a thorough histopathological examination, alongside a thoughtful recommendation of careful immunohistochemical markers are necessary to reach the right diagnosis.

ABBREVIATIONS:

MC: Metaplastic carcinoma

EBT : Ectopic breast tissue

WHO : World Health Organization

IHC : Immunohistochemical

EGFR : Epidermal Growth Factor Receptor

REFERENCES

- 1) Huvos AG, Lucas JC, Jr, Foote FW, Jr (1973). Metaplastic breast carcinoma. Rare form of mammary cancer. N Y State J Med 73: 1078–1082.
- 2) Wargotz ES, Deos PH, Norris HJ (1989). Metaplastic carcinomas of the breast. II. Spindle cell carcinoma. Hum Pathol 20: 732–740.
- 3) Lakhani SR, Ellis IO, Shnitt SJ, et al. WHO classification of tumours. Vol. 4: WHO classification of tumours of the breast. 4. Lyon: IARC Press; 2012.
- 4) Fisher ER, Palekar AS, Gregorio RM, Paulson JD (1983). Mucoepidermoid and squamous cell carcinomas of breast with reference to squamous metaplasia and giant cell tumors. Am J Surg Pathol 7: 15–27.
- 5) Karim RZ, Gerega SK, Yang YH, Spillane A, Carmalt H, Scolyer RA, Lee CS (2010). p16 and pRb immunohistochemical expression increases with increasing tumour grade in mammary phyllodes tumours. Histopathology 56: 868–875
- 6) Stalsberg H, Thomas DB (1993). Age distribution of histologic types of breast carcinoma. Int J Cancer 54: 1–7
- 7) Weigelt B, Reis-Filho JS (2009). Histological and molecular types of breast cancer: is there a unifying taxonomy? Nat Rev Clin Oncol 6: 718–730.
- 8) Syed A. Hoda, Edi Brogi, Frederick C. Koerner, Paul Peter Rosen, 4th ed. Philadelphia, PA: Lippincott Williams and Wilkins; 2014.
- 9) De Cholnoky T. Accessory breast tissue in the axilla. N Y State J Med. 1951;51:2245–2248.
- 10) Rosen PP, Oberman HA. Atlas of tumor pathology: tumors of the mammary gland. 3th ed. Bethesda, Maryland Armed Forces Institute of Pathology, 1993; 203-206.
- 11) Marshall MB, Moynihan JJ, Frost AL, Evans SR. Ectopic breast cancer: case report and literature review. Surg Oncol. 1994;3:295–304.
- 12) Nihon-Yanagi Y, Ueda T, Kameda N, Okazumi S (2009) A case of ectopic breast cancer with a literature review. Surg Oncol 20: 1-8.
- 13) Viscont G, Eliahi Y, Van Ginkel RJ, Bart J, Werker PM. Approach and management of primary ectopic breast carcinoma in the axilla: Where are we? A comprehensive historical literature review. J Plast Reconstr Aesthet Surg. 2001;64:E1–E11.
- 14) Carter MR, Hornick JL, Lester S, Fletcher CD (2006). Spindle cell (sarcomatoid) carcinoma of the breast: a clinicopathologic and immunohistochemical analysis of 29 cases. Am J Surg Pathol 30: 300–309.
- 15) Günhan-Bilgen I, Memi A, Ustün EE, et al. Metaplastic carcinoma of the breast: Clinical, mammographic, and sonographic findings with histopathologic correlation. AJR Am J Roentgenol. 2002;178:1421–5.
- 16) Barnes PJ, Boutilier R, Chiasson D, Rayson D (2005). Metaplastic breast carcinoma: clinical-pathologic characteristics and HER2/neu expression. Breast Cancer Res Treat 91: 173–178.
- 17) Pezzi CM, Patel-Parekh L, Cole K, Franko J, Klimberg VS, Bland K (2007). Characteristics and treatment of metaplastic breast cancer: analysis of 892 cases from the National Cancer Data Base. Ann Surg Oncol 14: 166–173.
- 18) Downs-Kelly E, Nayeemuddin KM, Albarracin C, Wu Y, Hunt KK, Gilcrease MZ (2009). Matrix-producing carcinoma of the breast: an aggressive subtype of metaplastic carcinoma. Am J Surg Pathol 33: 534–541.
- 19) Oberman HA (1987). Metaplastic carcinoma of the breast. A clinicopathologic study of 29 patients. Am J Surg Pathol 11: 918–929.

- 20) Adem C, Reynolds C, Adlakha H, Roche PC, Nascimento AG (2002). Wide spectrum screening keratin as a marker of metaplastic spindle cell carcinoma of the breast: an immunohistochemical study of 24 patients. *Histopathology* 40: 556–562.
- 21) Koker MM, Kler CG (2004). p63 expression in breast cancer: a highly sensitive and specific marker of metaplastic carcinoma. *Am J Surg Pathol* 28: 1506–1512.
- 22) Hennessy BT, Giordano S, Broglio K, Duan Z, Trent J, Buchholz TA, Babiera G, Hortobagyi GN, Valero V (2006). Biphasic metaplastic sarcomatoid carcinoma of the breast. *Ann Oncol* 17: 605–613.
- 23) Reis-Filho JS, Milanezi F, Steele D, Savage K, Simpson PT, Nesland JM, Pereira EM, Lakhani SR, Schmitt FC (2006). Metaplastic breast carcinomas are basal-like tumours. *Histopathology* 49: 10–21.
- 24) Moten AS, Jayaraja SN, Willis AI. Spindle cell carcinoma of the breast: a comprehensive analysis. *Am J Surg*. 2016;211:716–21.
- 25) Dunne B, Lee AH, Pinder SE, et al. An immunohistochemical study of metaplastic spindle cell carcinoma, phyllodes tumor and fibromatosis of the breast. *Hum Pathol*. 2003;34(10):1009–15.
- 26) Wargotz ES, Norris HJ (1990). Metaplastic carcinomas of the breast. IV. Squamous cell carcinoma of ductal origin. *Cancer* 65: 272–276.
- 27) Davis WG, Hennessy B, Babiera G, Hunt K, Valero V, Buchholz TA, Sneige N, Gilcrease MZ (2005). Metaplastic sarcomatoid carcinoma of the breast with absent or minimal overt invasive carcinomatous component: a misnomer. *Am J Surg Pathol* 29: 1456–1463.

How To Cite This Article:

S. Berrada, M. Quaboul, L. Elhamri, Y. Benchamkha, M. Khouchani, H. Rais *A Metaplastic Carcinoma Of Ectopic Breast In Axilla Mimicking A Cutaneous Epidermoid Carcinoma : A Differential Diagnosis Not To Disregard Br J Pharm Med Res , Vol.04, Issue 01, Pg.1636-1642, January - February 2019. ISSN:2456-9836 Cross Ref DOI : <https://doi.org/10.24942/bjpmr.2019.460>*

Source of Support: Nil

Conflict of Interest: None declared

Your next submission with [British BioMedicine Publishers](#) will reach you the below assets

- Quality Editorial service
- Swift Peer Review
- E-prints Service
- Manuscript Podcast for convenient understanding
- Global attainment for your research
- Manuscript accessibility in different formats (Pdf, E-pub, Full Text)
- Unceasing customer service



Track the below URL for one-step submission

<http://www.britishbiomedicine.com/manuscript-submission.aspx>